Aorta

Ascending aorta

Aortic arch

Anterior view

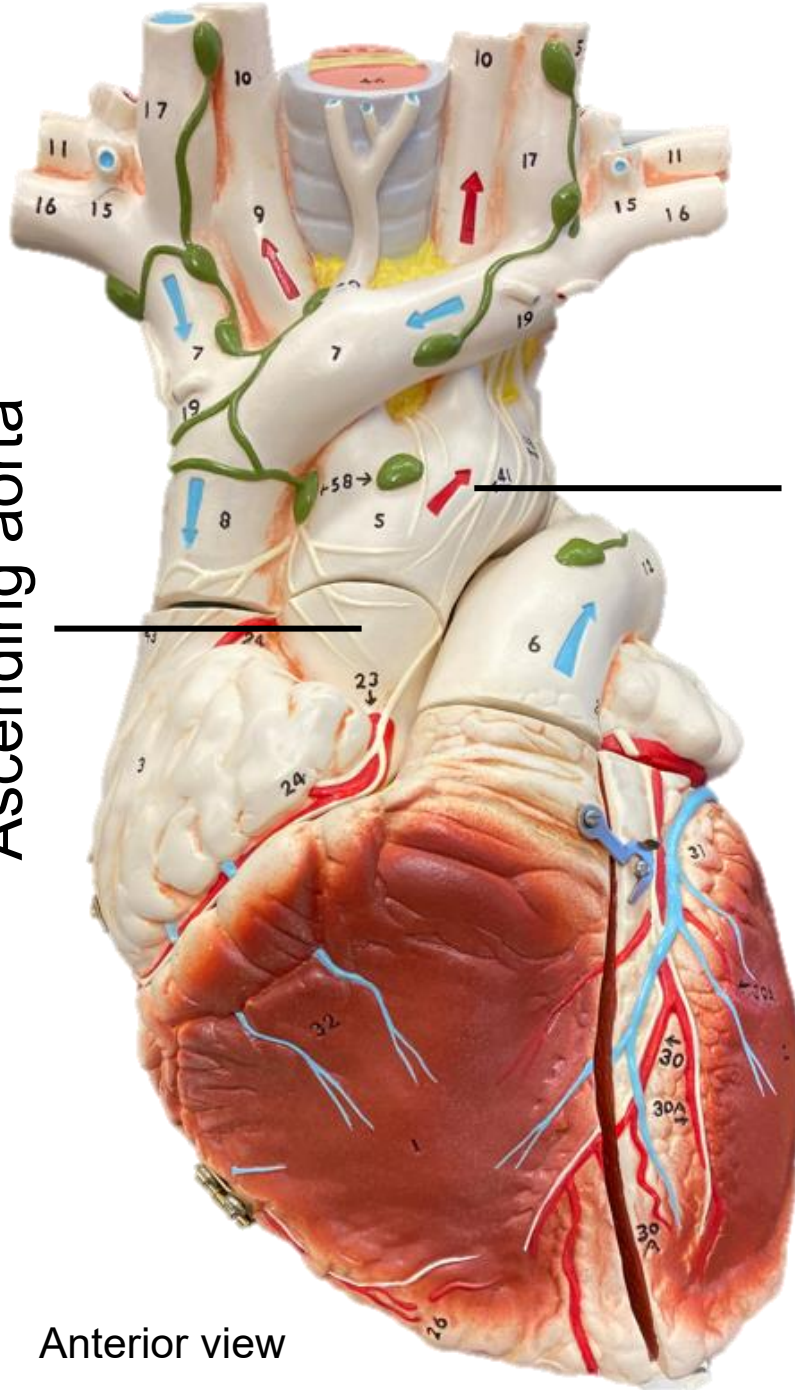

Descending aorta

Posterior view

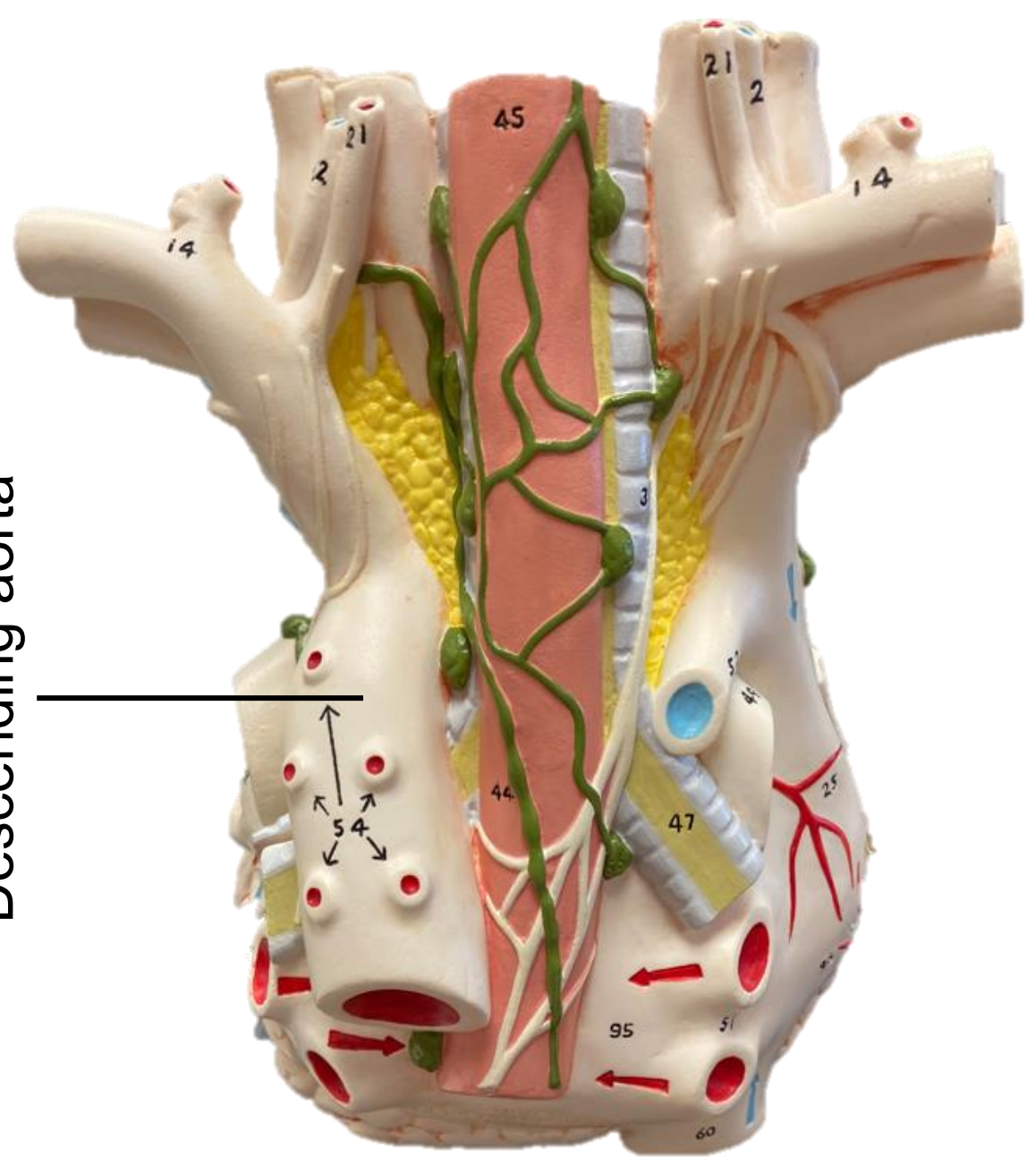

Valves and Associated Structures

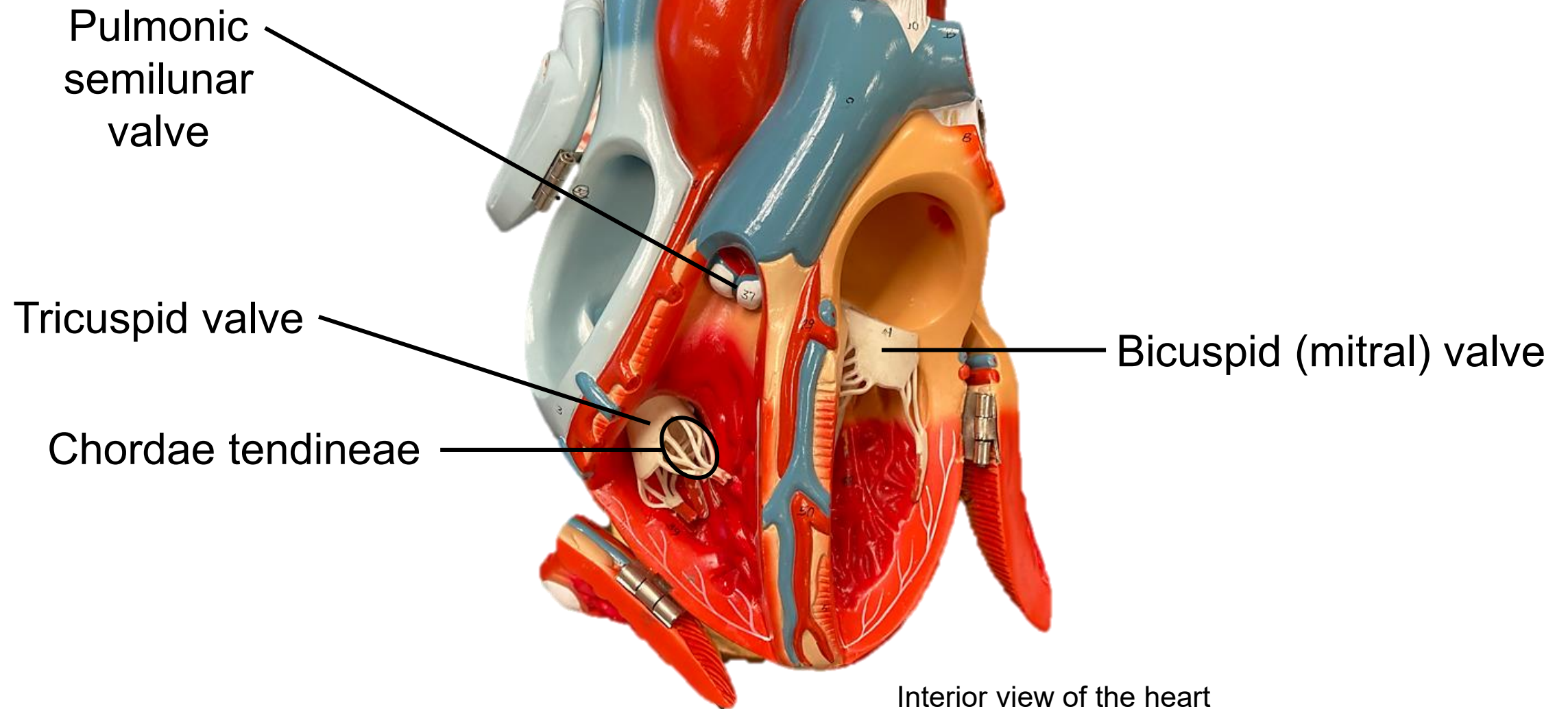

Valves and Associated Structures





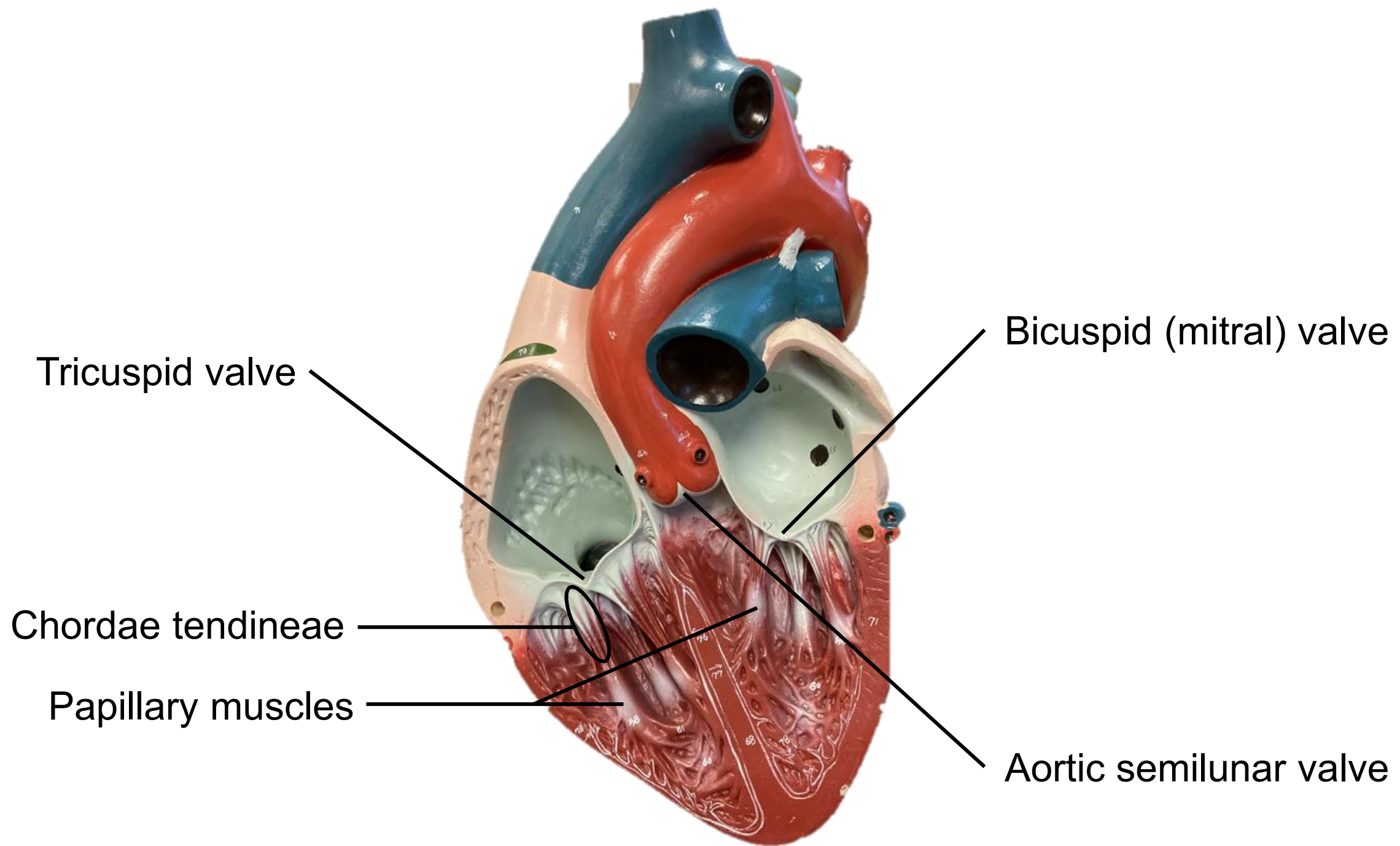

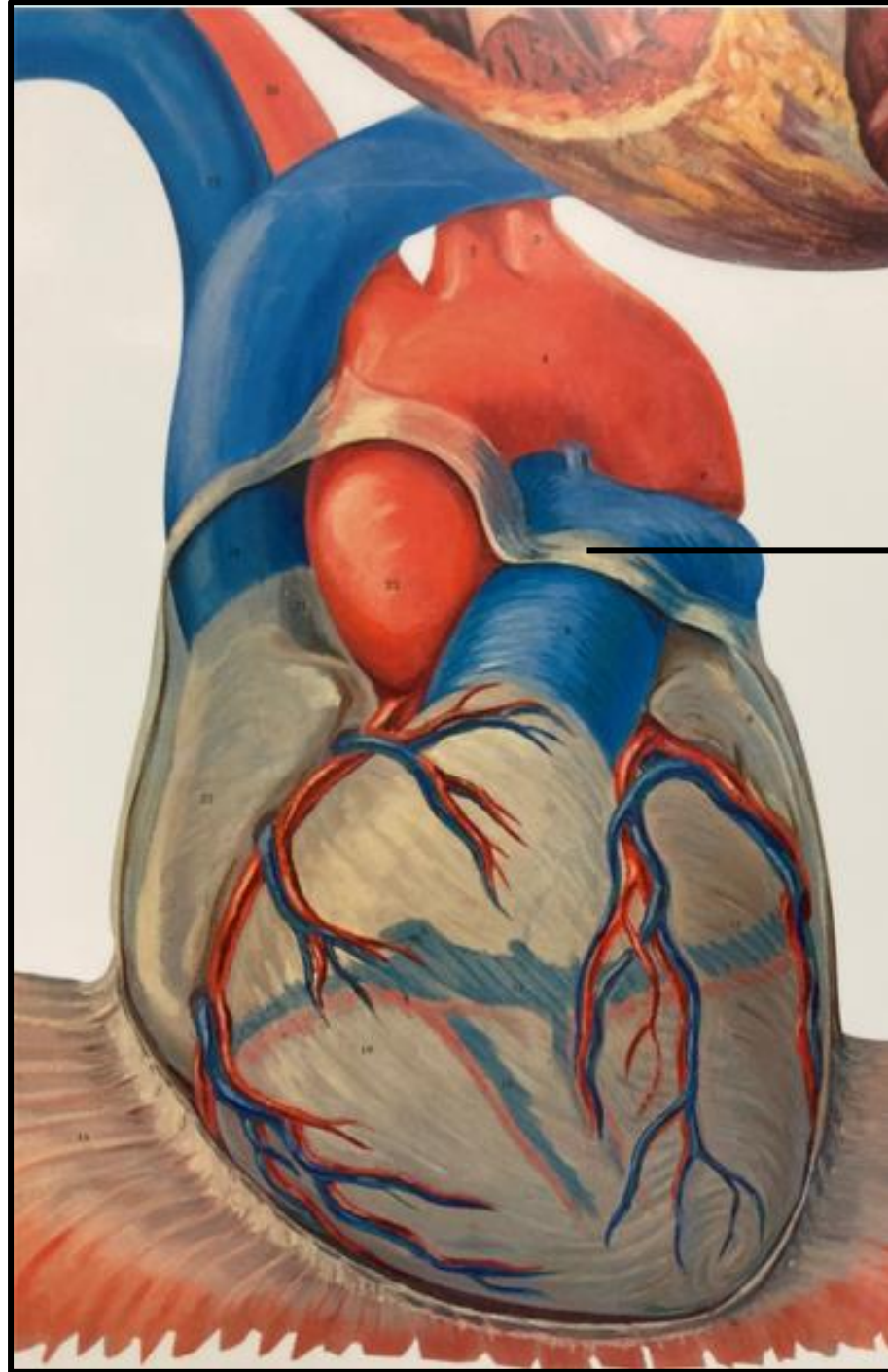

Fibrous pericardium

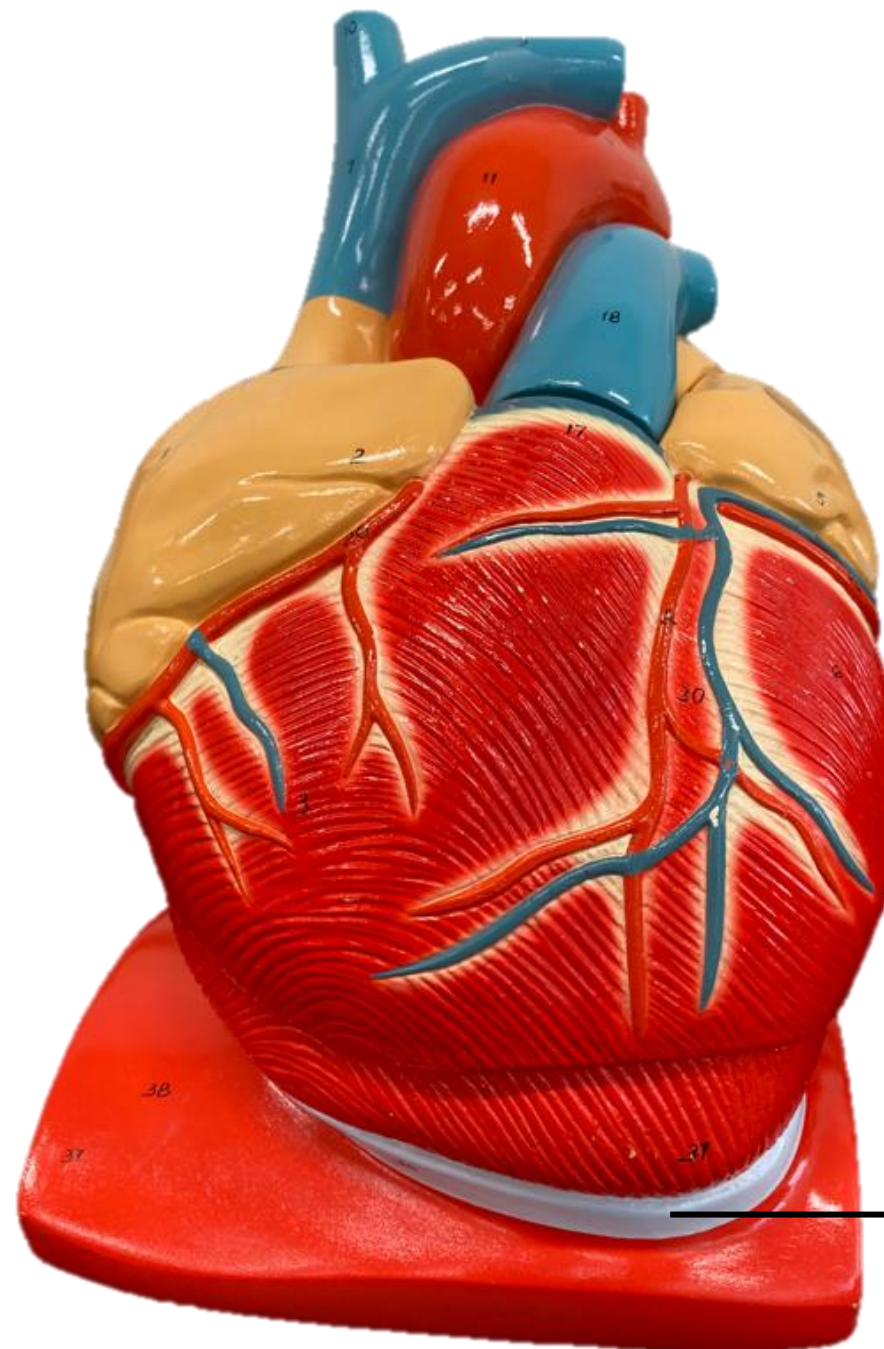

Fibrous pericardium

Tissues

Parietal pericardium

Visceral pericardium (epicardium)

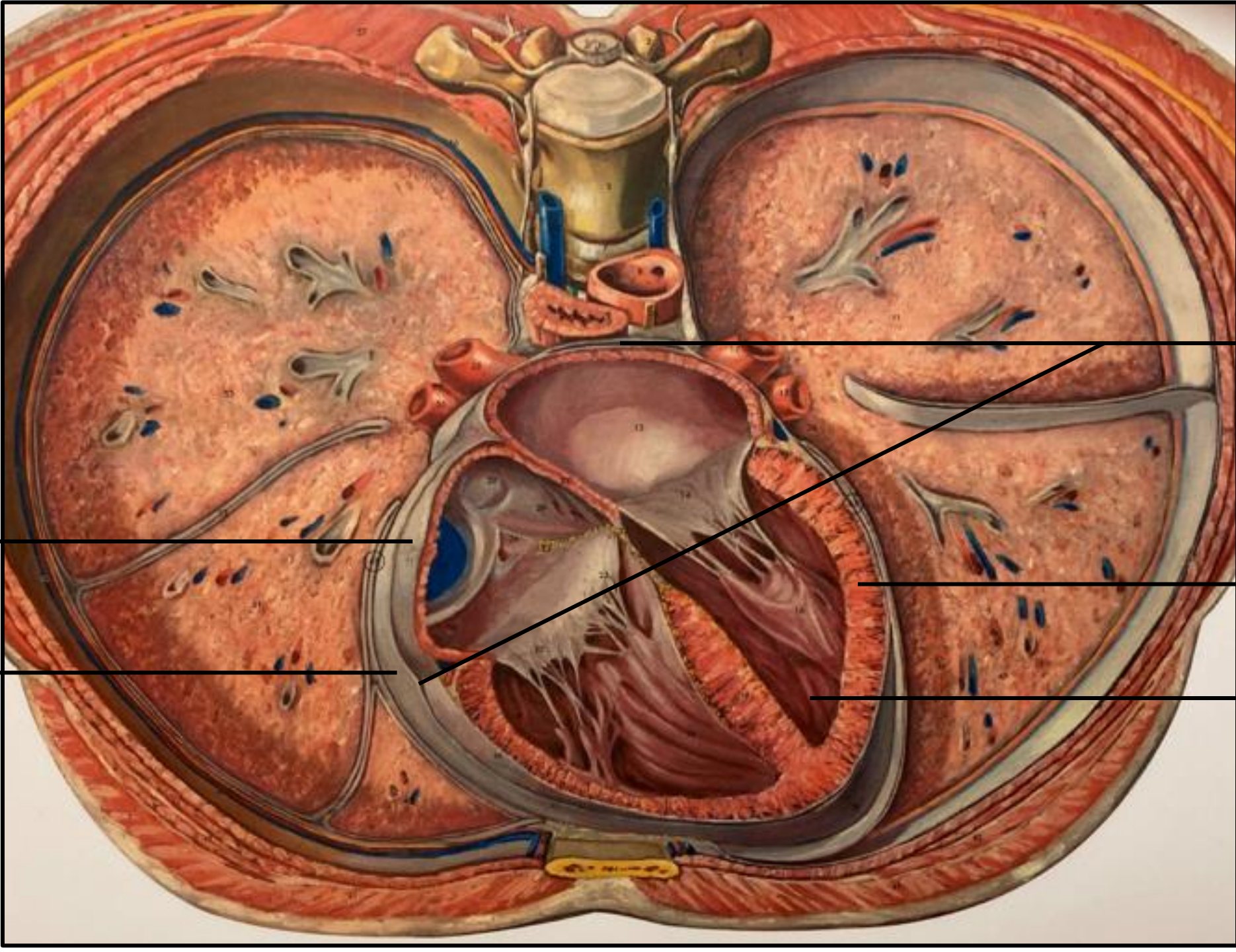

Endocardium

Pericardial cavity

Myocardium

Chambers and Associated Structures



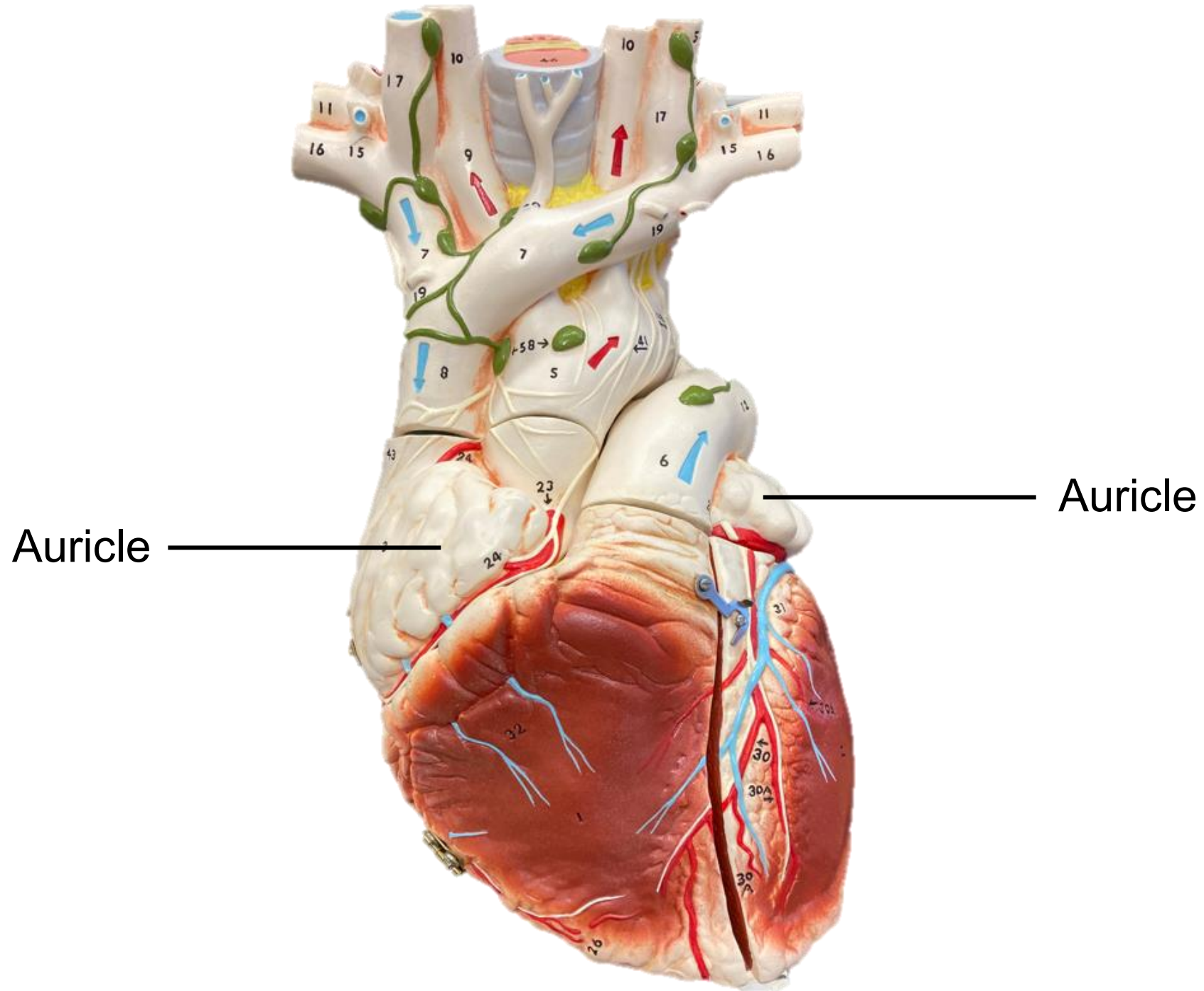

Chambers and Associated Structures

Right atrium

Left atrium

Right ventricle

Left ventricle



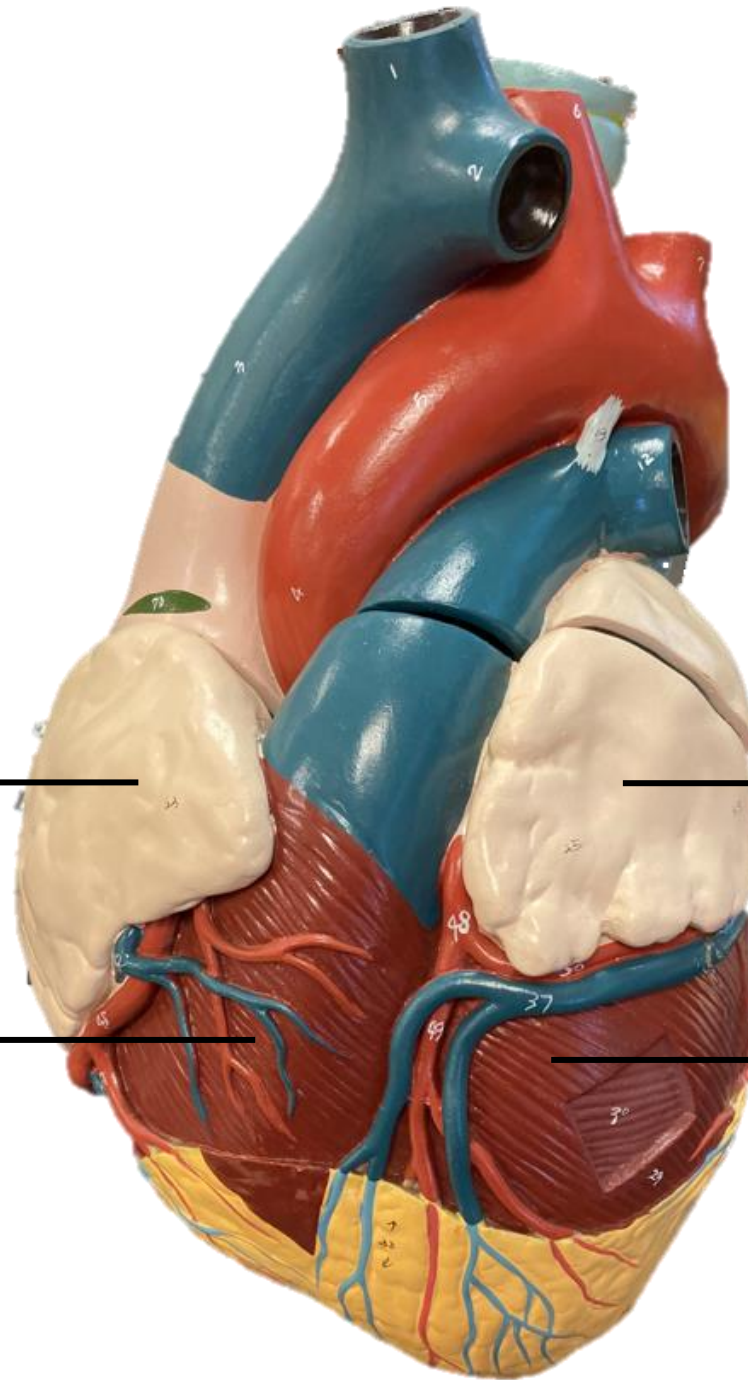

Chambers and Associated Structures

Right atrium

Right ventricle

Left atrium

Left ventricle



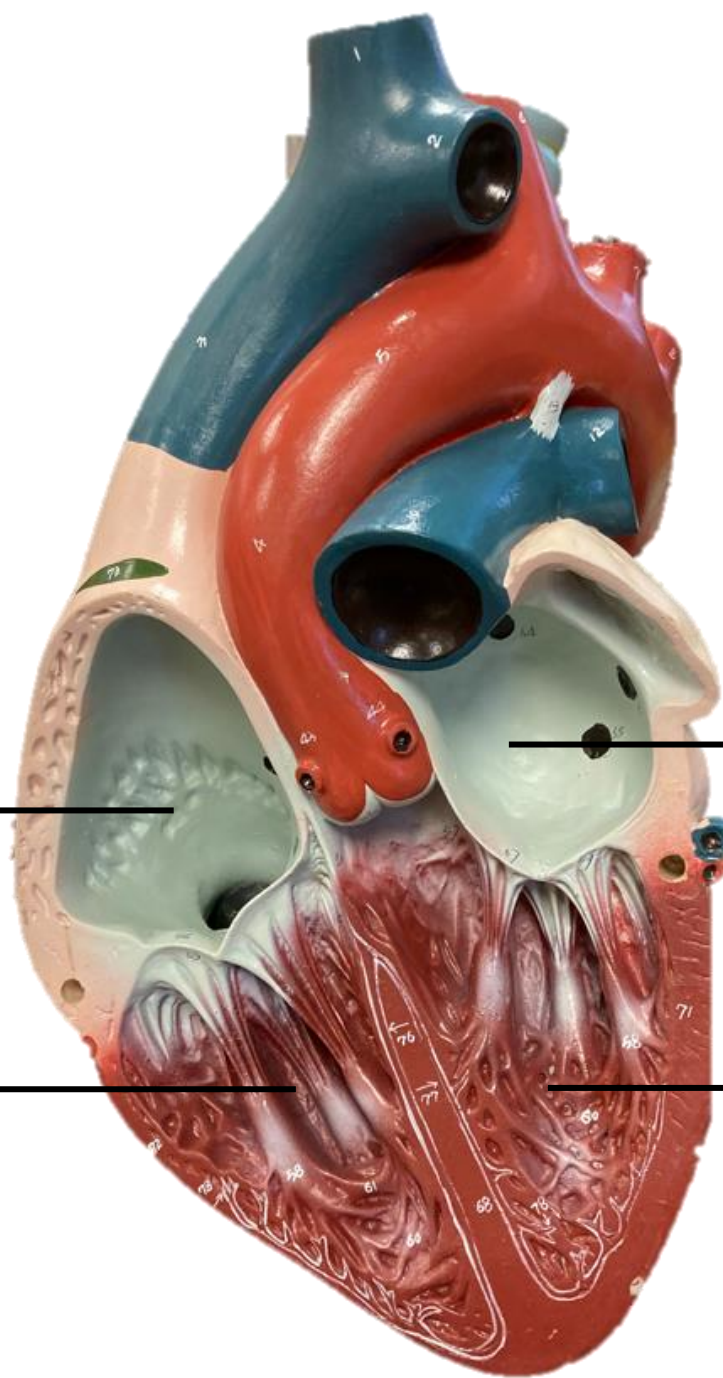

Chambers and Associated Structures

Interatrial septum



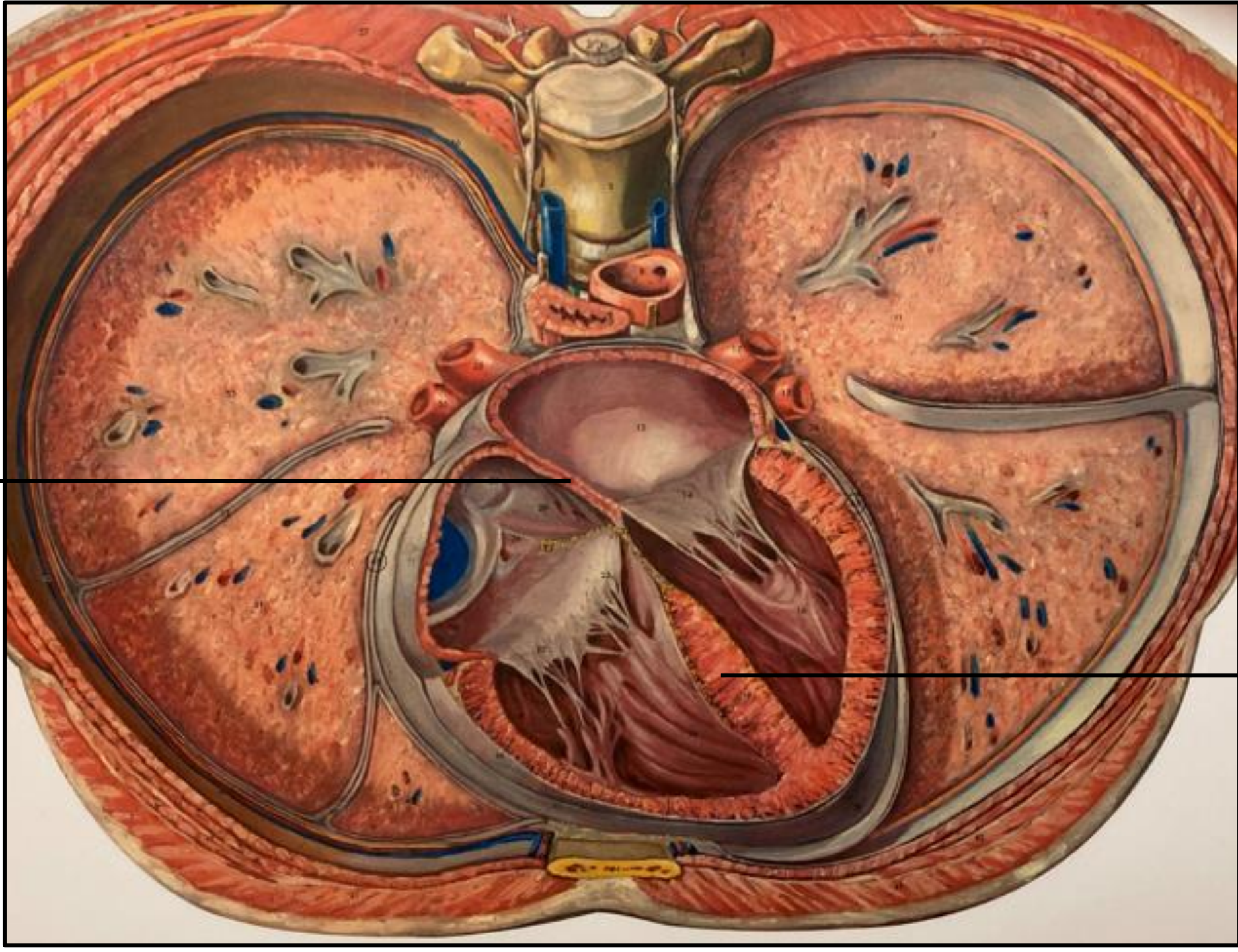

Interventricular septum

Chambers and Associated Structures

Fossa ovalis



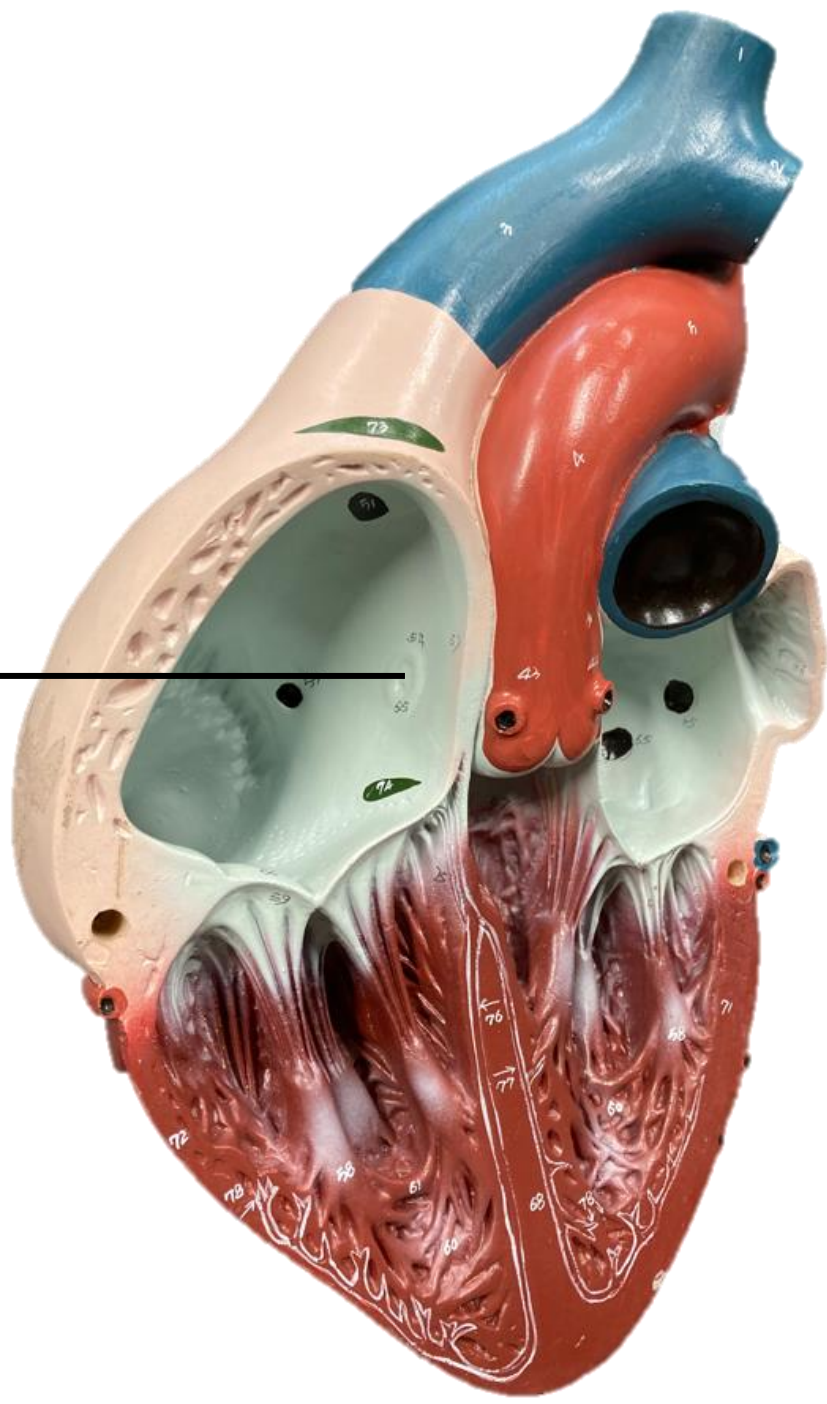

Blood Vessels of Myocardium

Opening to
coronary artery



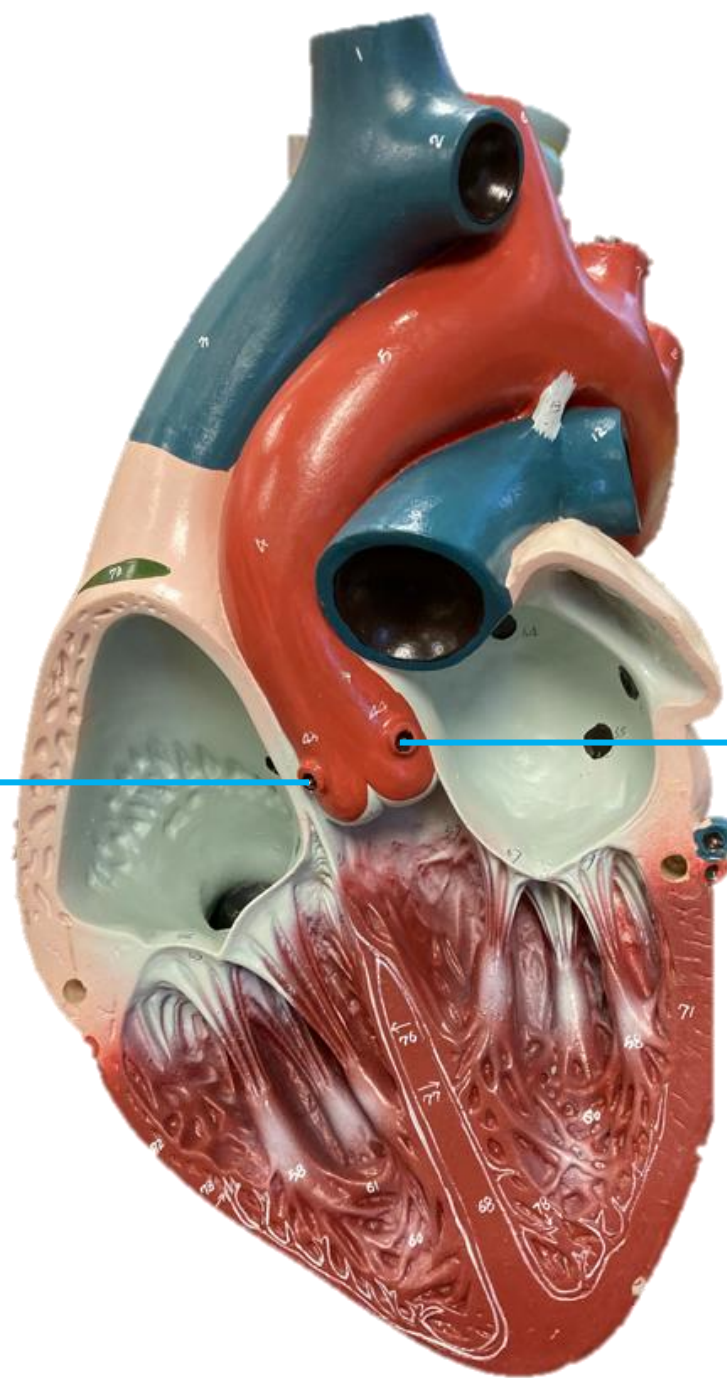

Opening to
coronary artery

Blood Vessels of Myocardium

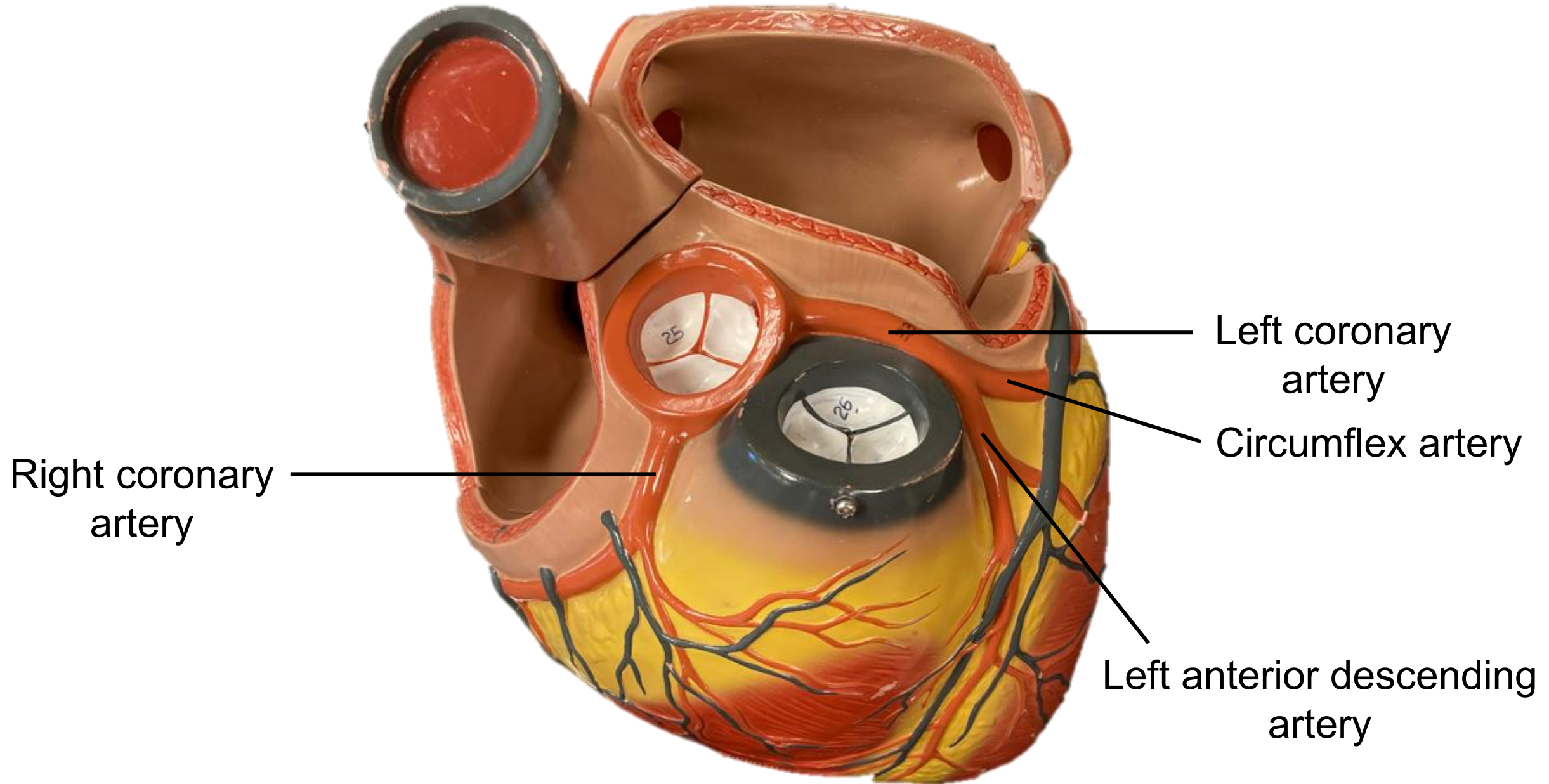

Blood Vessels of Myocardium

Right coronary artery
Marginal artery



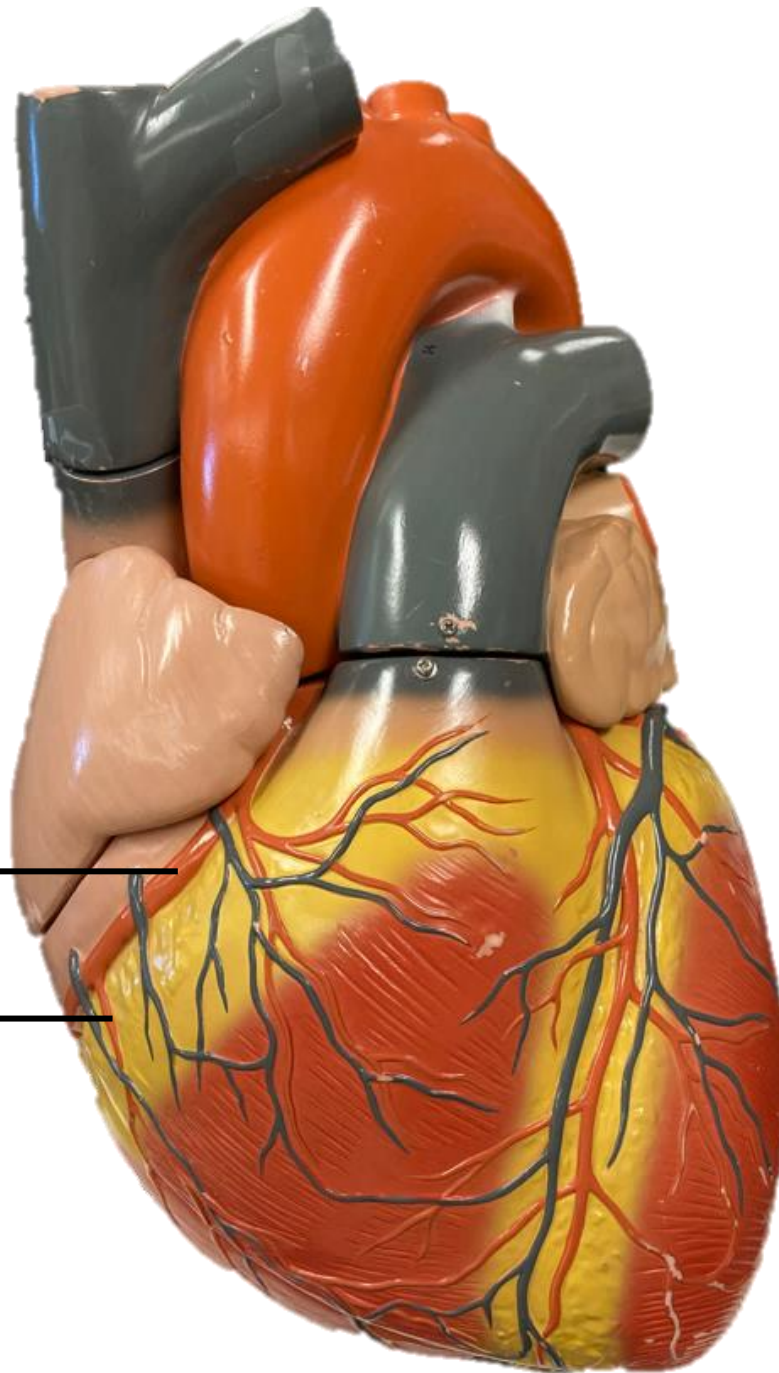

Blood Vessels of Myocardium

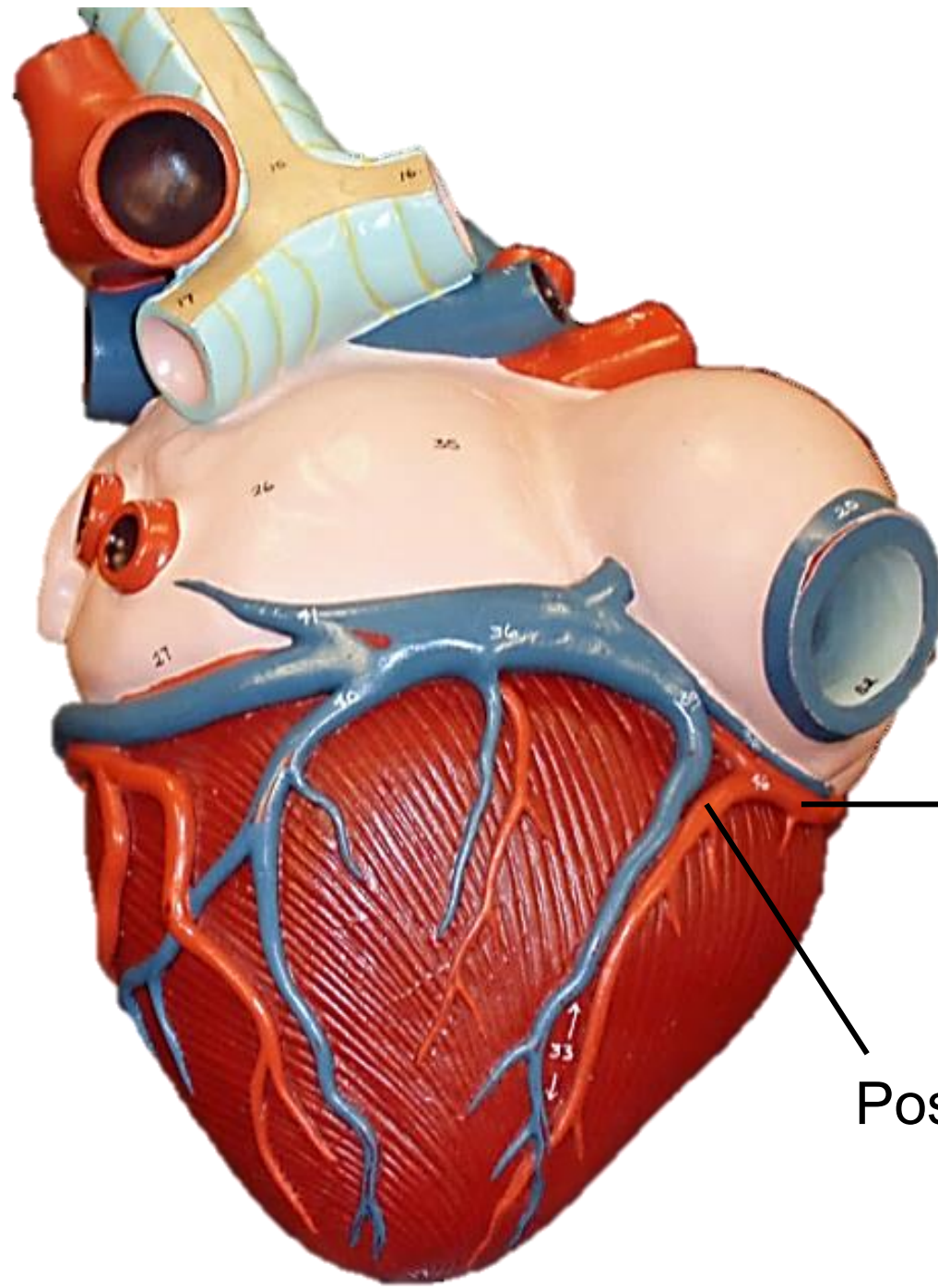

Right coronary artery

Posterior interventricular artery

Blood Vessels of Myocardium

Opening to
coronary sinus



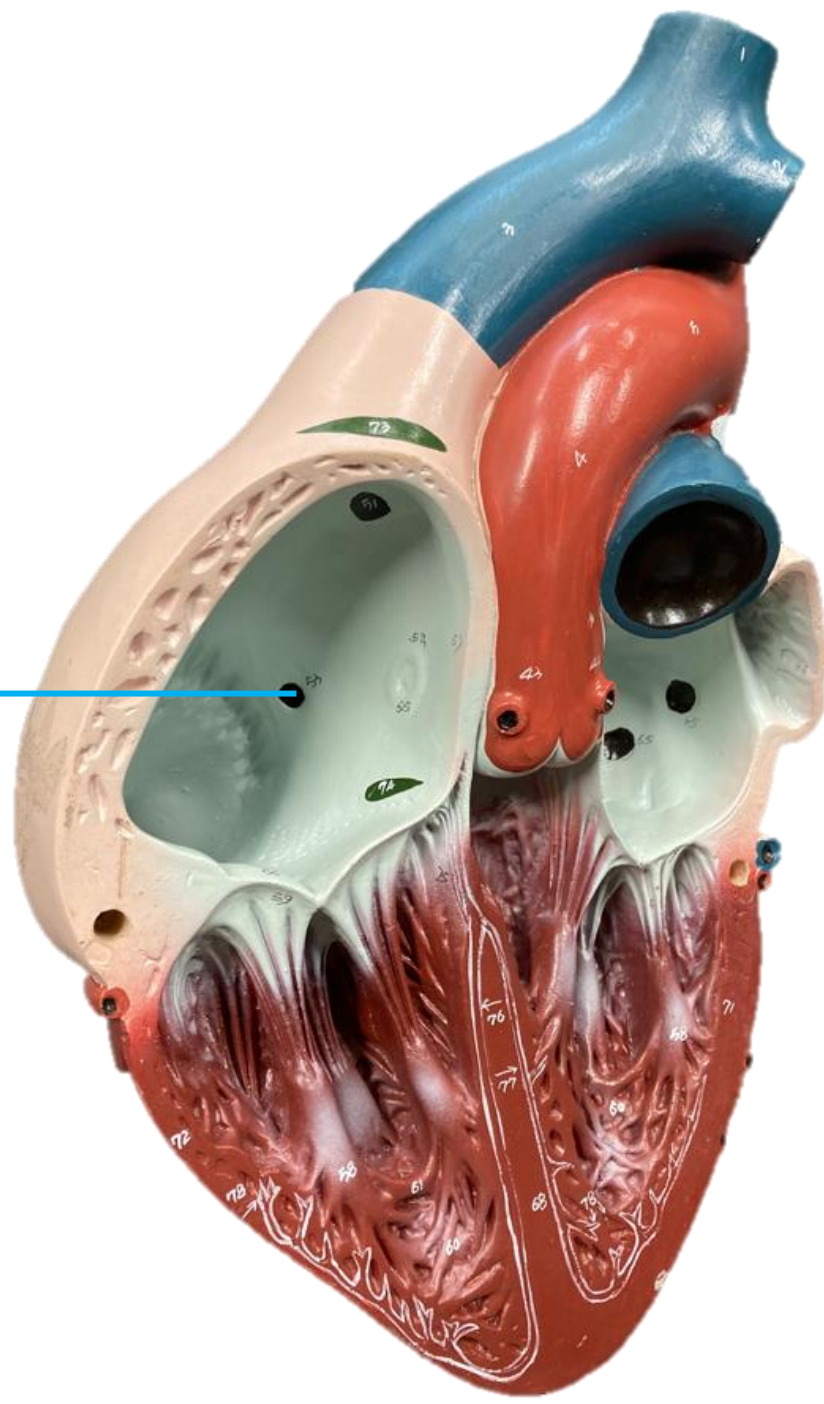

Blood Vessels of Myocardium

Coronary sinus

Cardiac vein



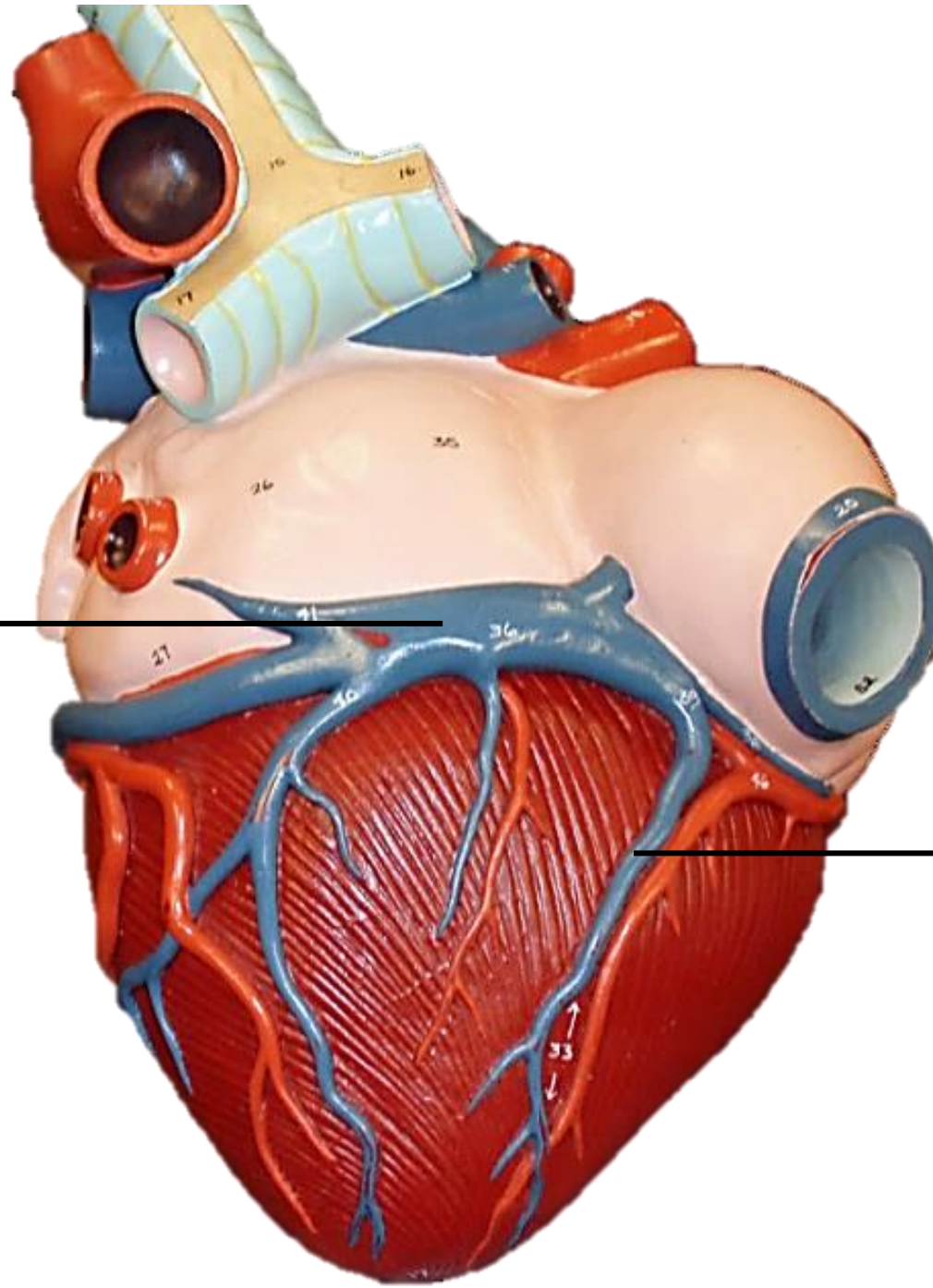

Pulmonary Blood Vessels and Associated Structures

Ligamentum
arteriosum

Left pulmonary artery

Left pulmonary veins

Pulmonary trunk



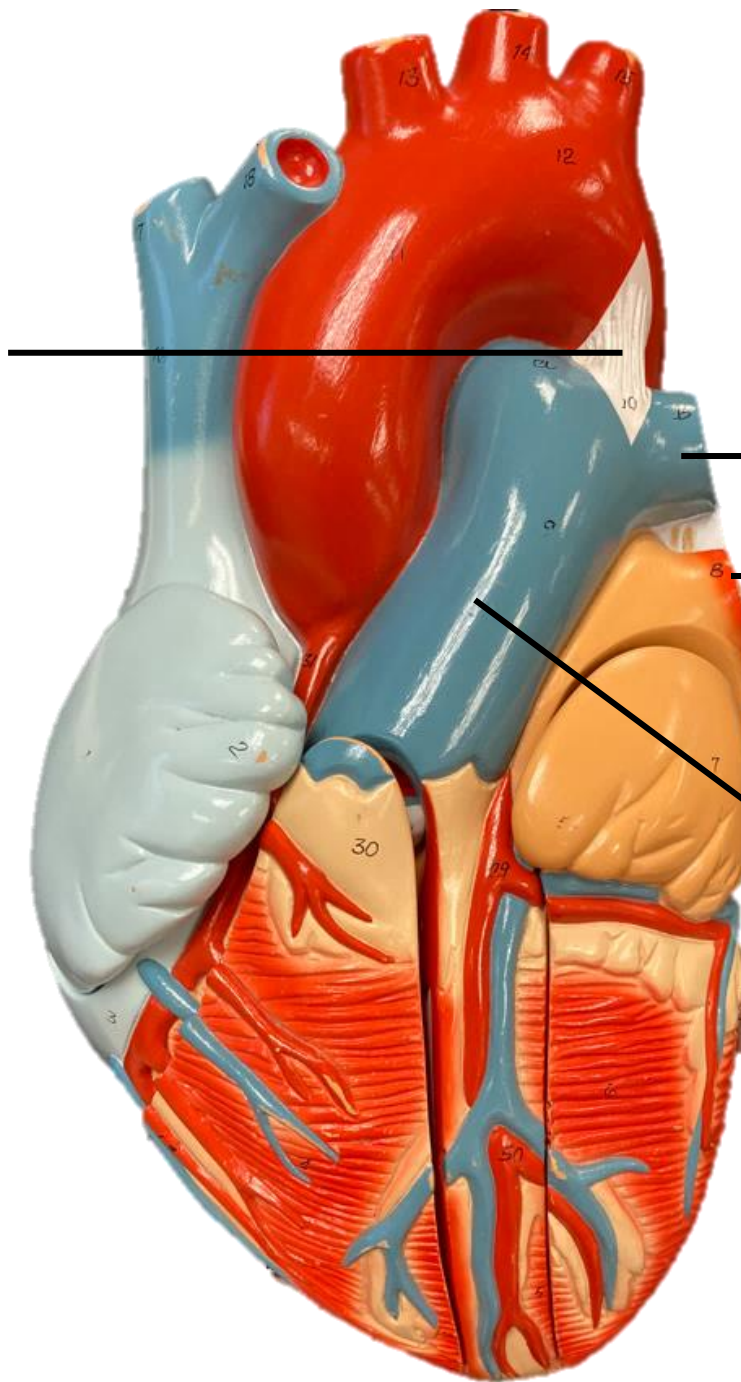

Pulmonary Blood Vessels and Associated Structures

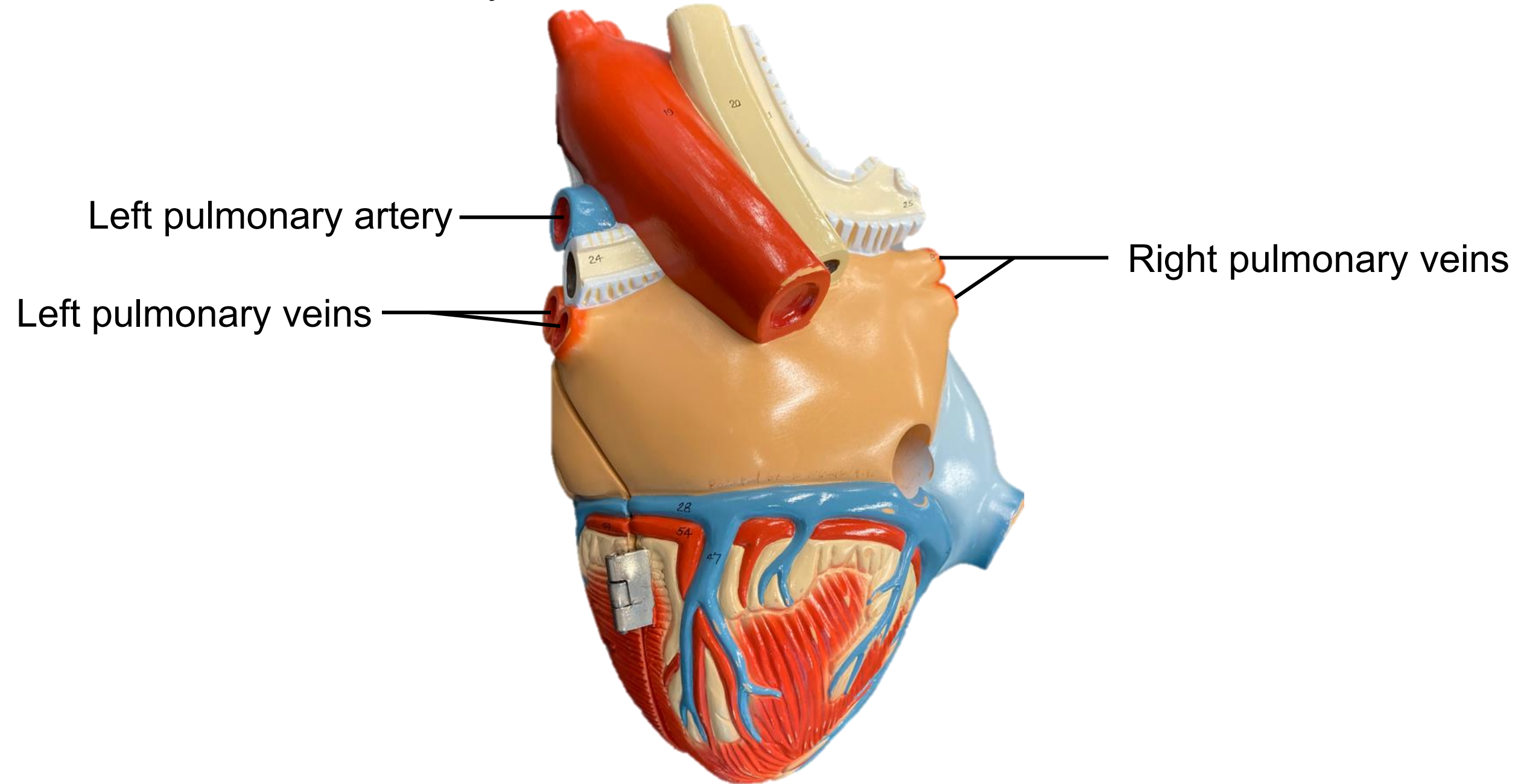

Pulmonary Blood Vessels and Associated Structures

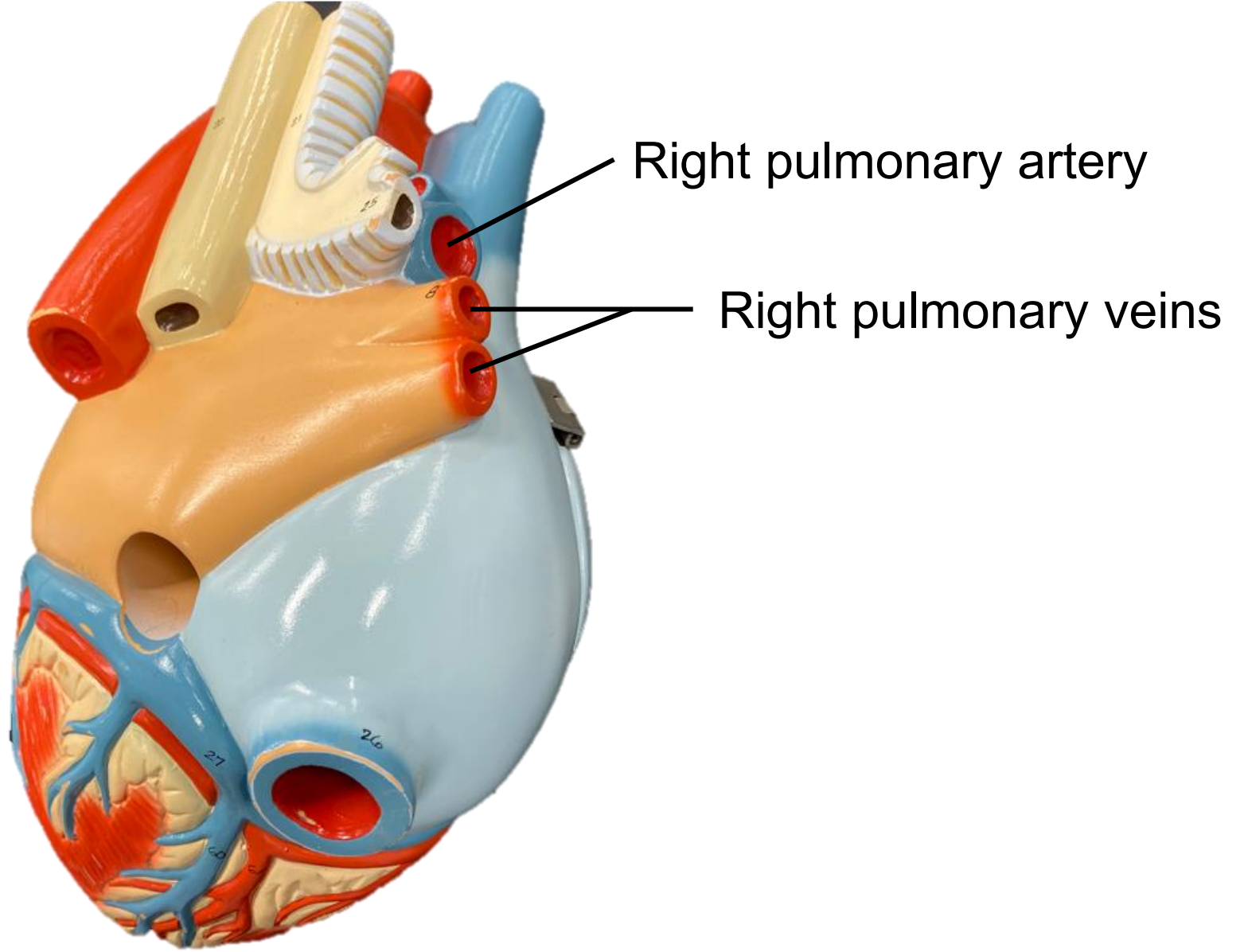

Vena Cava

Superior
vena
cava



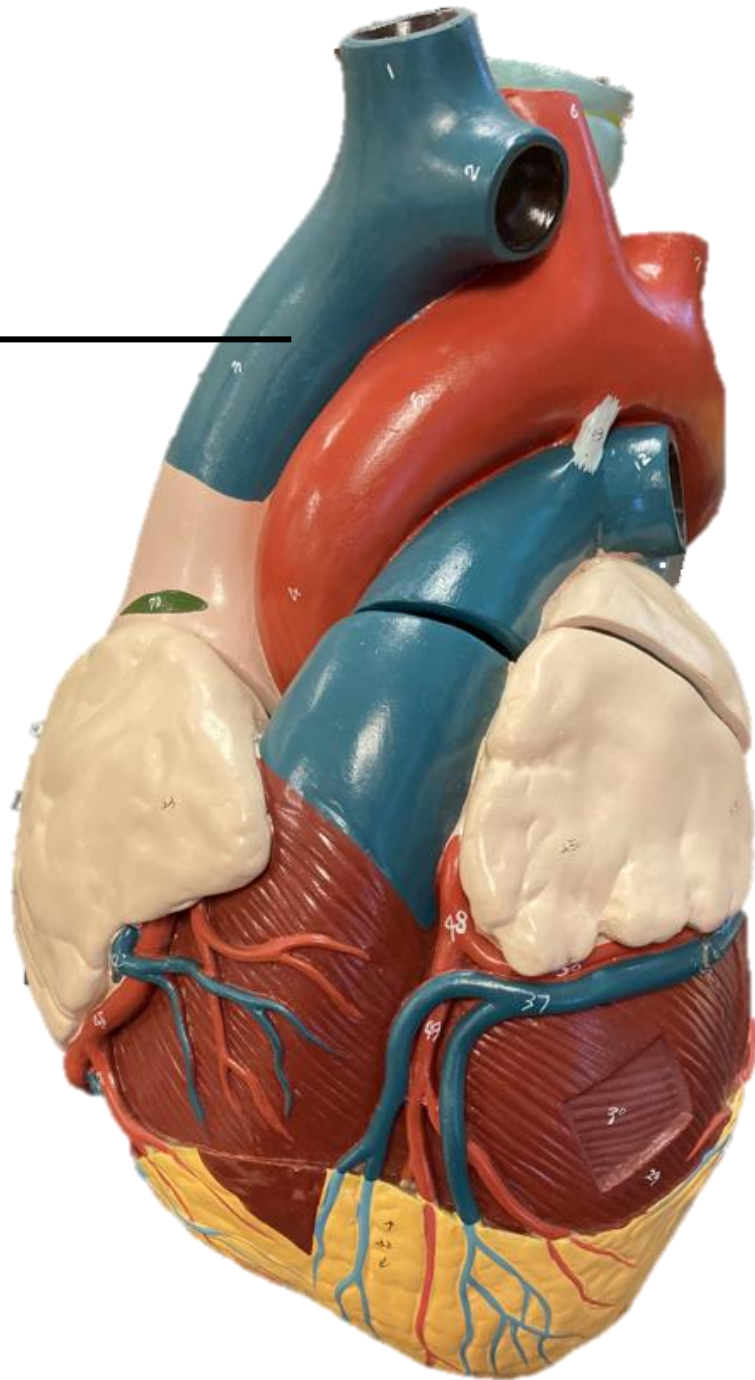

Vena Cava



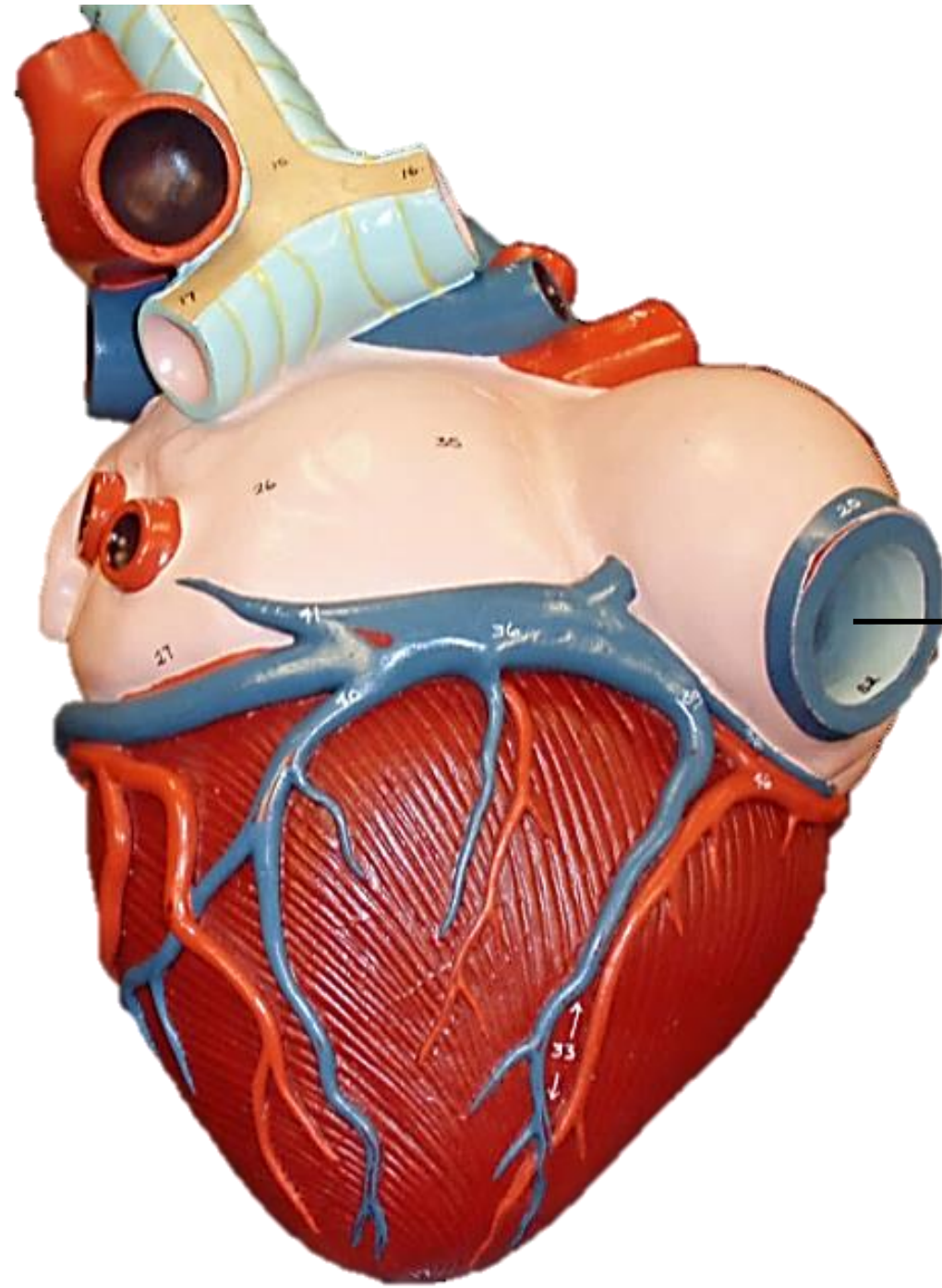

Inferior
vena
cava